

Saturday, October 22, 11

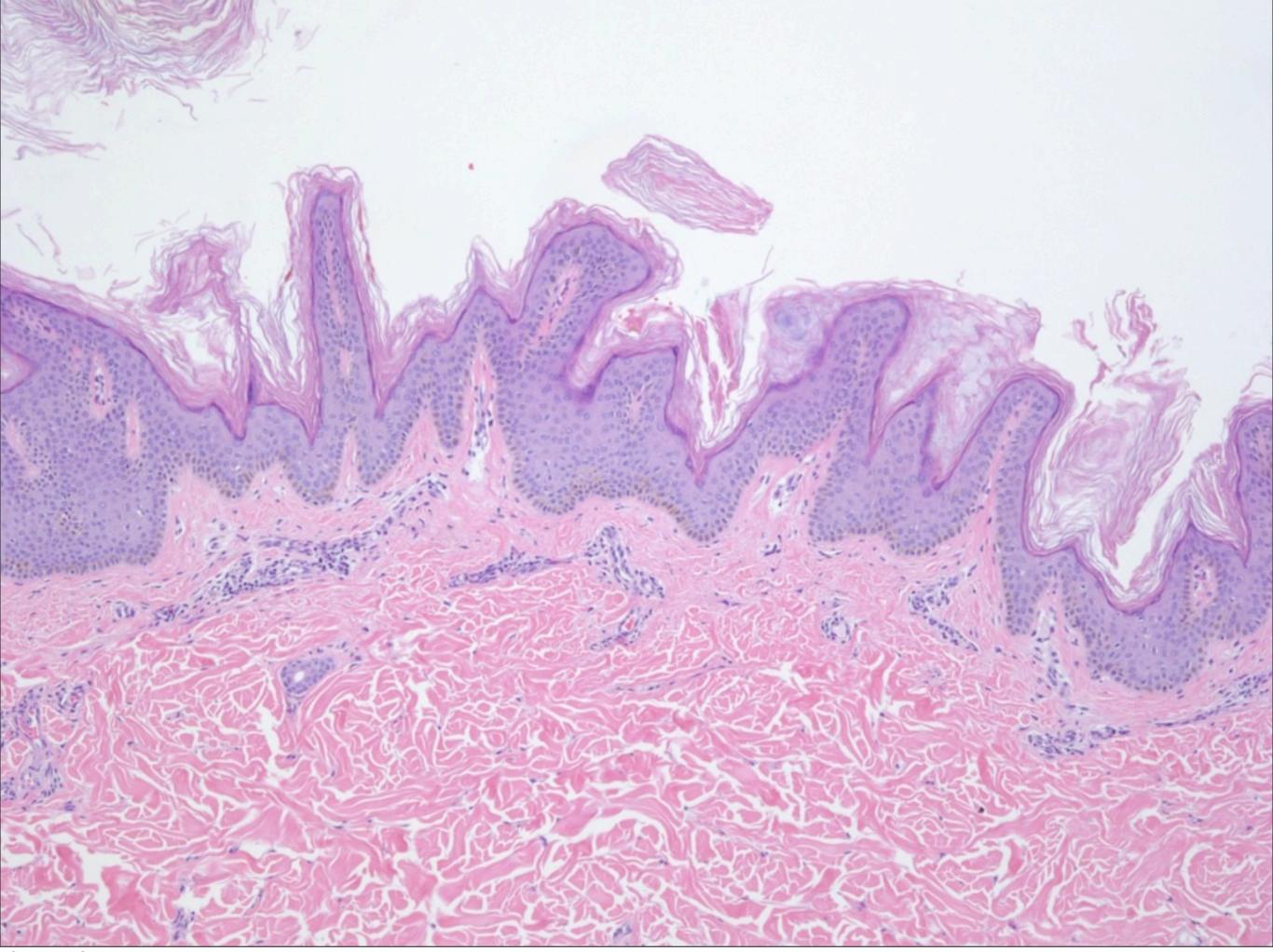

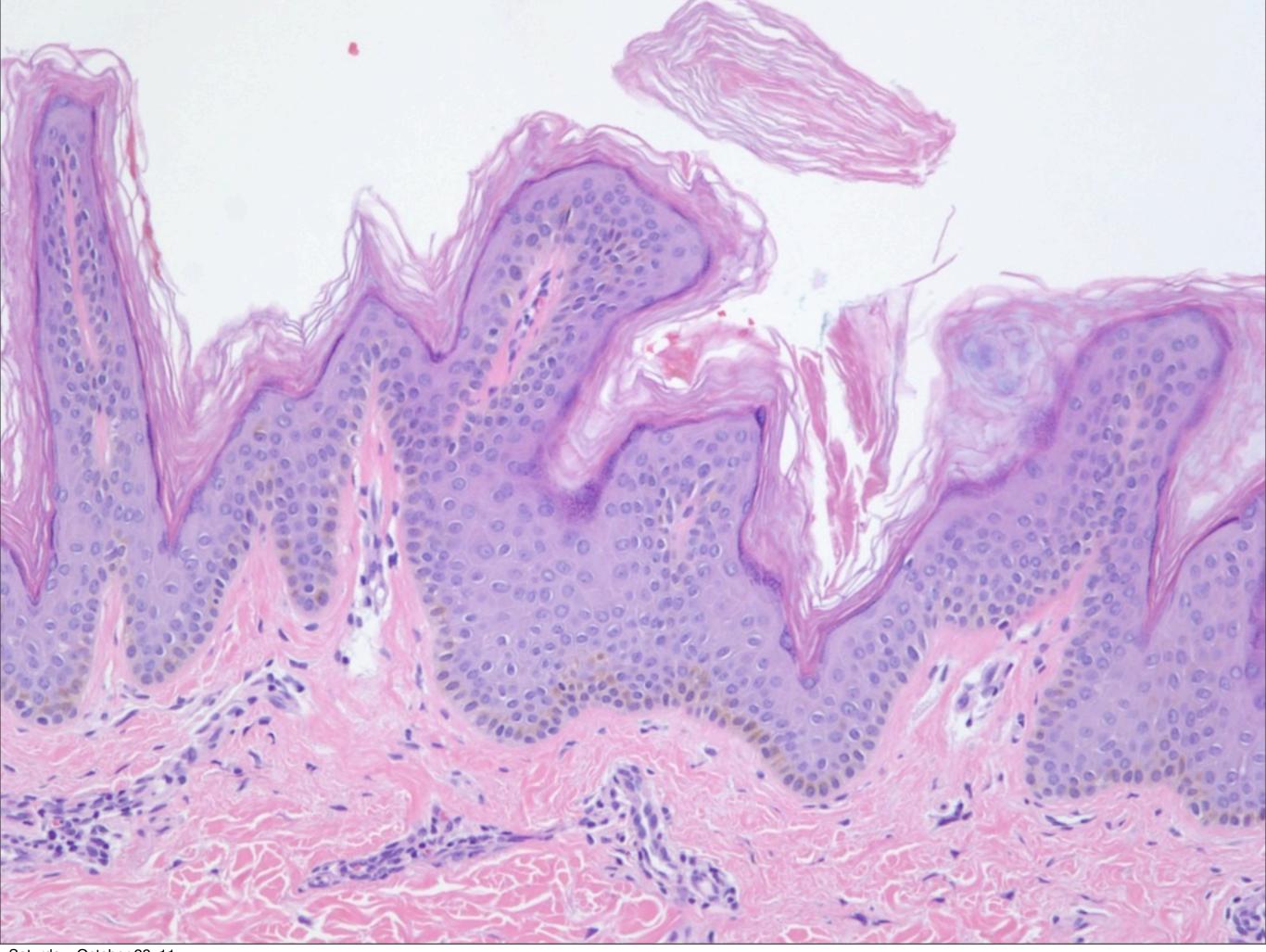

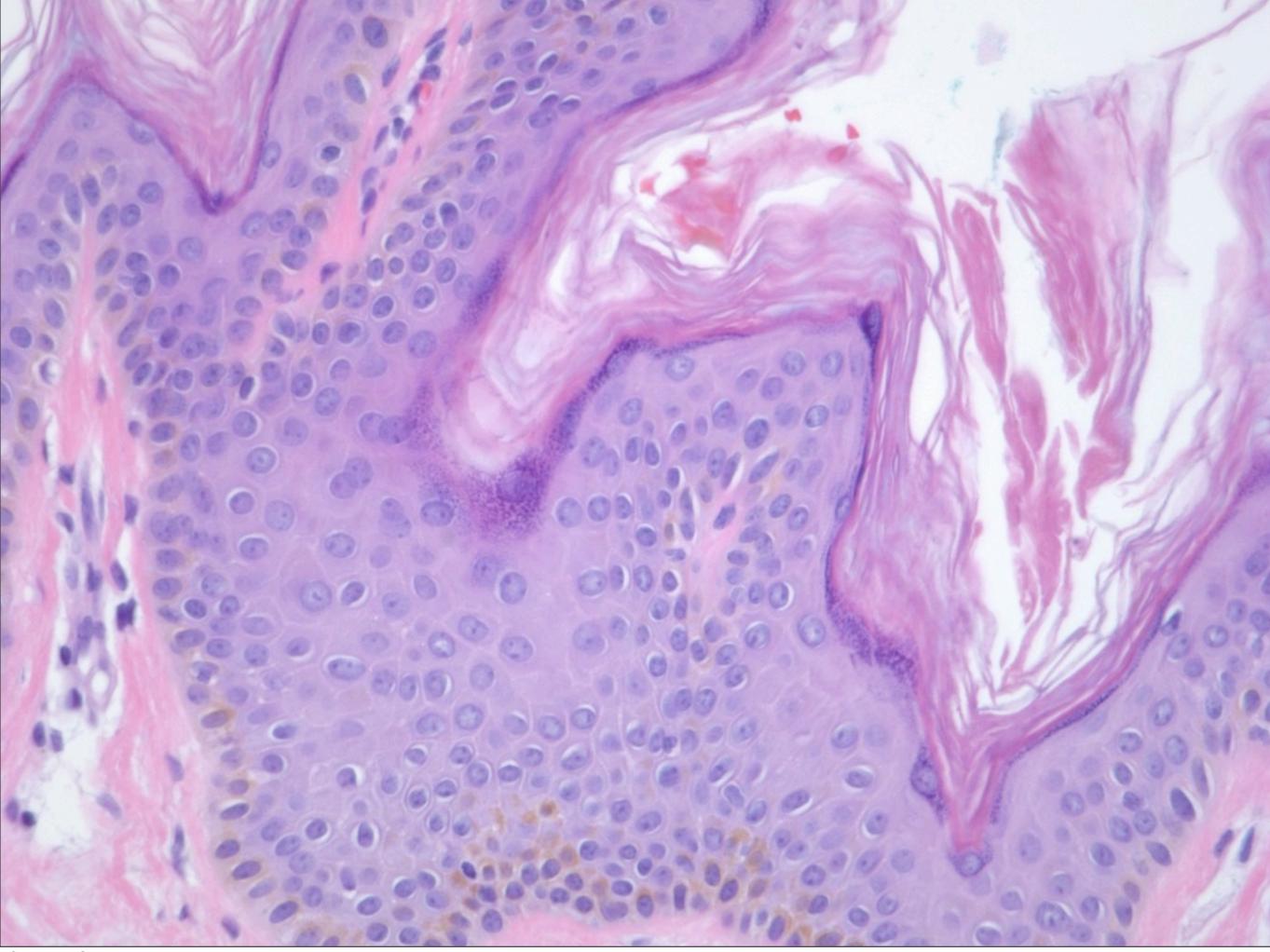

Changes Consistent with Epidermal Nevus

Notes

- Epidermal nevi may resemble seborrheic keratosis or resolving verruca vulgaris
- Clinical pathologic correlation is recommended

